

VHS Clinical Signs

Photos from Dr. Mohamed Faisal, MSU



**Hemorrhagic areas
on skin – Gizzard
Shad, Lake St Clair**

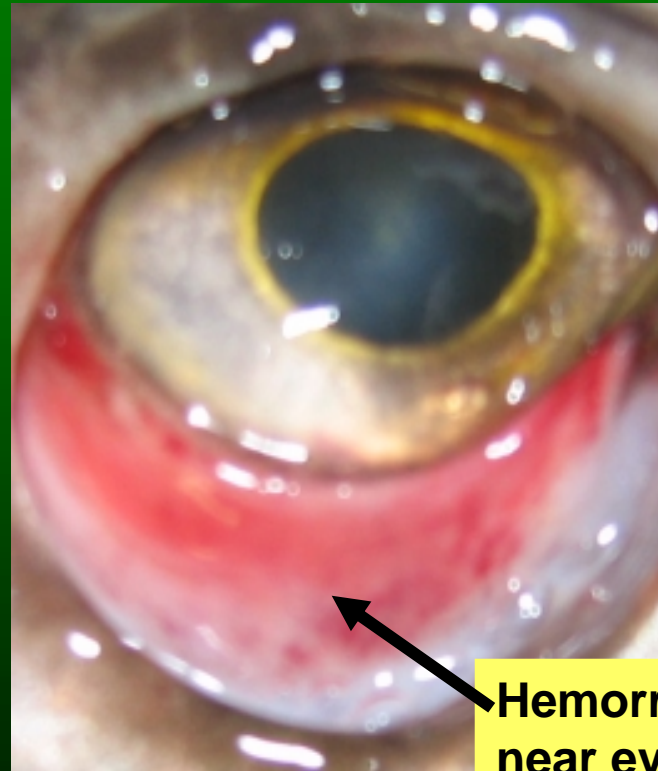

**Hemorrhagic areas
near eye – Yellow
perch, Lake St.
Clair**

VHS Clinical Signs

Photos from Dr. Mohamed Faisal, MSU



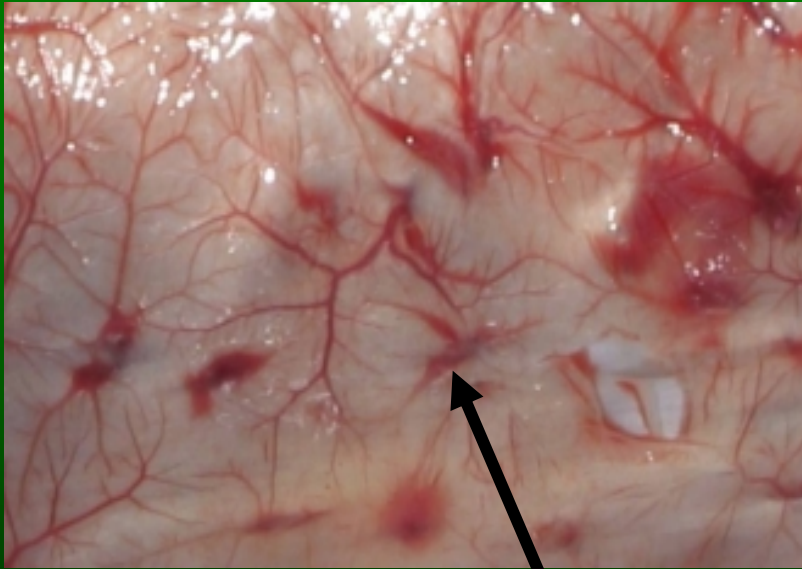

Typical hemorrhagic areas in swim bladder – Yellow perch, Lake St. Clair



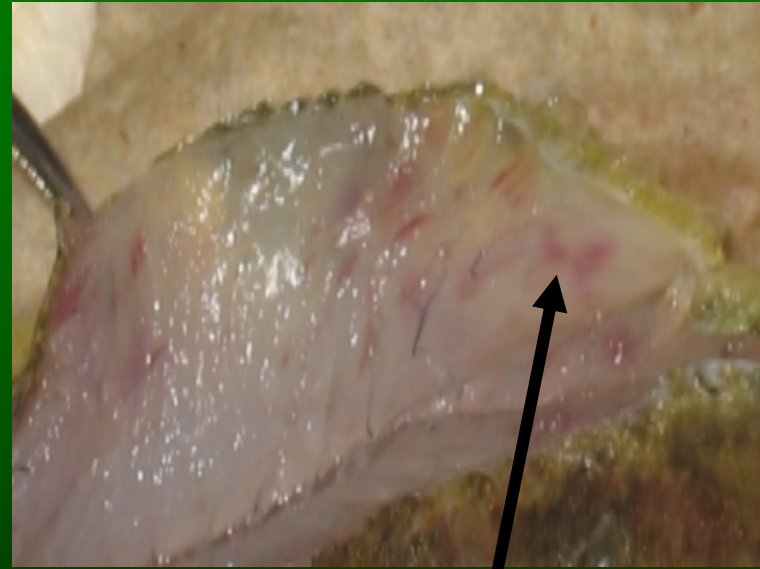

Hemorrhagic areas in muscle tissue – Yellow perch, Lake St. Clair